

Med Rec No: OB	Indications:
DOB: 1980-04-01	
Gender: F	
Age: 30	Equip. Used:
Height: 68.00 in	Location:
Weight: 150.00 lbs	Sonographer: Mark Duane Smith
Study Time: 1:40 PM	Referring: sample group
	Reading: sample radiology group

Study Quality: Excellent

Estimated Gestational Age:

EDD by LMP: _____
 EDD by Current US: 20 weeks 1 days
 EDD by GA: 20 weeks 1 days

General Info

Gravida: 2 PARA: 1 Diabetes: _____ Gestations: _____

Fetal Anatomy A

Crown-rump length: _____ BPD: 4.59 cm 19 weeks 6 days Head Circumference: 17.65 cm 19 weeks 6 days Abdominal Circumference: 15.38 cm 20 weeks 4 days Femur: 3.28 cm 20 weeks 2 days Nuchal Translucency: 0.3 cm Cardiac Rate: 149 cm	<u>Amniotic Fluid Index:</u> RUQ: 4.33 cm RLQ: 3.14 cm LUQ: 3.9 cm LLQ: 3.52 cm
--	---

Maternal Anatomy

Cervix: _____ Uterus: _____
 Fibroid: _____

<u>Right Adnexa</u> Ovary Appearance: abnormal Ovary: _____ Cyst: _____	<u>Left Adnexa</u> Ovary Appearance: not seen Ovary: _____ Cyst: _____
--	---

Findings:

Fetal Anatomy A: Sonographic evaluation of the gravid uterus identifies a single intrauterine gestation in vertex position. Placenta posterior. Normal gestational sac. There is normal fetal cardiac activity. The heart rate is 149 bpm. Amniotic fluid volume is normal. BPD is 4.59 cm corresponding to 19 weeks and 6 days. Head circumference is 17.65 cm corresponding to 19 weeks and 6 days. Abdominal circumference is 15.38 cm corresponding to 20 weeks and 4 days. Femur measures 3.28 cm corresponding to 20 weeks and 2 days. Nuchal translucency is 0.3 mm. Amniotic Fluid Index: RUQ 4.33 cm. RLQ 3.14 cm. LUQ 3.9 cm. LLQ 3.52 cm.
 Abnormal appearance of face and palate, stomach and bladder.

Maternal Anatomy: Abnormal right ovary. The left ovary is not seen.

Conclusions:
 Single intrauterine gestation, 20 weeks 1 days.
 Face and palate, stomach, bladder appear abnormal.

PRELIMINARY Pending Approval



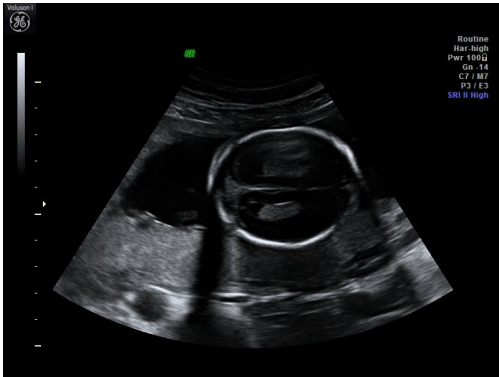

Head



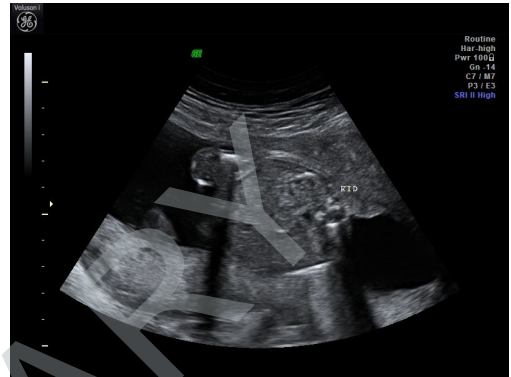

Foot

